

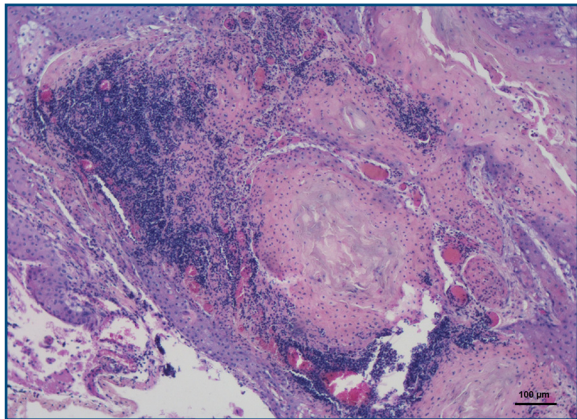


Figure 3. *Microscopic examination.* Peritumoral multifocal lymphoplasmacytic infiltrates. H&E. (original objective 10X).